

## Case Reports

# Dual Ectopic Thyroid: A Case Report and Review of the Literature

Alina Fernández-Genao<sup>1</sup><sup>(0)</sup>, Dahiana Collado<sup>2</sup><sup>(0)</sup>, Noemí Acevedo<sup>1</sup><sup>(0)</sup>, Pamela Collado<sup>3</sup><sup>(0)</sup>, José Arturo Restituyo Rosario<sup>4</sup><sup>(0)</sup>, Cleiry García<sup>5</sup><sup>(0)</sup>

<sup>1</sup> School of Medicine, Pontificia Universidad Católica Madre y Maestra,

- <sup>2</sup> Department of Internal Medicine, Hospital Metropolitano de Santiago,
- <sup>3</sup> Department of Internal Medicine, Clínica Corominas,
- <sup>4</sup> Department of General Surgery, Hospimed,

<sup>5</sup> Department of Endocrinology, Clínica Corominas

Journal of Brown Hospital Medicine

Vol. 3, Issue 1, 2024

#### **Article Information**

Keywords: endocrinology, thyroid diseases, thyroid dysgenesis, thyroid gland, ectopic thyroid https://doi.org/10.56305/001c.91542

Submitted: November 15, 2023 EST

Accepted: December 28, 2023 EST

#### BACKGROUND

During embryonic development, the thyroid gland descends along the thyroglossal duct from the blind foramen to its anatomical position in the anterior portion of the trachea.<sup>1</sup> Occasionally, errors occur during gland migration, resulting in what is known as ectopic thyroid tissue.<sup>2</sup> A disruption at the beginning of migration results in thyroid tissue at the base of the tongue, the most common location (90%).<sup>1,3</sup> Similarly, incomplete migration results in high cervical thyroid tissue, while excessive migration may result in mediastinal (<1%)<sup>4</sup> or pericardiac<sup>1</sup> thyroid tissue. Other locations include the palatine tonsils, axilla, descending aorta, gastrointestinal system, adrenal gland, and reproductive system.<sup>2</sup> We present a woman in the Dominican Republic with dual ectopic thyroid that was incidentally discovered.

### CASE PRESENTATION

A 69-year-old woman with a known history of hypertension, type 2 diabetes, and untreated thyroid goiter diagnosed seven years ago was evaluated by the gastroenterology department due to a history of dyspeptic symptoms, asthenia, aphonia, and chronic fatigue. The patient was referred to the internal medicine department for preanesthesia evaluation before undergoing an upper gastrointestinal endoscopy. Physical examination showed a symmetrical, cylindrical neck with a mass with irregular borders in the anterior region. Routine laboratory tests and chest radiographs were indicated for pre-procedural evaluation. The chest radiograph showed tracheal devia-

#### Abstract

Ectopic thyroid tissue is an uncommon anomaly, and the presence of dual ectopic thyroid tissues in a single patient is exceedingly rare. We describe a 69-year-old woman who presented with dyspeptic symptoms, asthenia, aphonia, and chronic fatigue. The patient was eventually found to have a multinodular goiter, cervical goiter, and mediastinal goiter. The patient underwent radical thyroidectomy and dissection, followed by treatment with levothyroxine. This report underscores the diagnostic challenges in complex presentations of ectopic thyroid tissue.

tion to the right. Therefore, other imaging studies were conducted. Ultrasonography findings revealed a multinodular thyroid goiter with cystic degenerations inside. The right lobe was 1.7 cm x 1.2 cm x 1.0 cm with a volume of 1.14 mL and a left lobe of 3.6 cm x 3.5 cm x 2.7 cm with a volume of 18.8 mL. Computed tomography (CT) scan of the neck and chest showed an intrathoracic thyroid goiter with associated calcifications, which caused the trachea and esophagus to be displaced to the right.

Laboratory work revealed a TSH level of 0.350 mlU/L (range: 0.3-4.2 mlU/L) and free T4 of 20.47 pmol/L (range: 12-22 pmol/L). Endocrinology referral for a biopsy of the mass was initially considered. However, due to the intrathoracic location of the mass and the presenting complaints, referral to the surgery department was prioritized. The patient underwent radical thyroidectomy and dissection (Figure 1) with subsequent biopsy of the mass, which yielded the following diagnoses: 1) benign follicular hyperplasia (multinodular goiter), 2) ectopic thyroid tissue with associated benign follicular hyperplasia (cervical goiter) (Figure 2A), 3) ectopic thyroid tissue with focal adenomatous changes within a context of benign follicular hyperplasia (mediastinal goiter) (<u>Fig-</u> <u>ure 2B</u>). During follow-up, the patient's dyspeptic symptoms had resolved, and the thyroid profile showed a TSH level of 6.90 mlU/L (range: 0.3-4.2 mlU/L). The patient was started on levothyroxine.

#### DISCUSSION

Thyroid ectopia cases occur in 1 per 100,000 to 300,000 persons in the general population, with a female-to-male

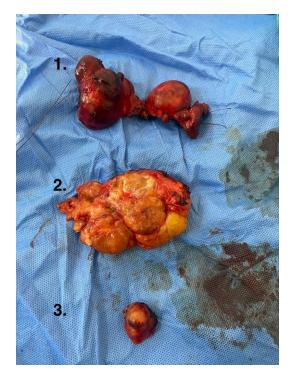

**Figure 1.** 1) Product of total thyroidectomy. The right lobe measured 4.5 cm x 3 cm x 2 cm, the isthmus 2 cm x 0.7 cm, and the left lobe 6 cm x 3.5 cm x 3 cm. 2) Retrosternal irregular grayish-yellowish soft tissue formation measuring 7 cm x 5 cm x 2.5 cm. 3) Soft tissue in the left lateral neck measuring 2.5 cm x 2 cm x 1 cm.

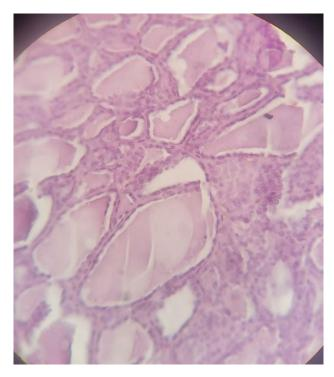

**Figure 2A.** Cervical tissue (in the left lateral neck) histology. Thyroid tissue in which the proliferated follicular structures are observed, formed by cells lacking atypia and colloid content

ratio of  $3-4:1^3$ . Likewise, the prevalence within the population with thyroid disease is 1 per 4,000 to 8,000 persons.<sup>3</sup> Although in most cases (47%) it is asymptomatic, it can present with dysphagia, dysphonia, hypernasality,

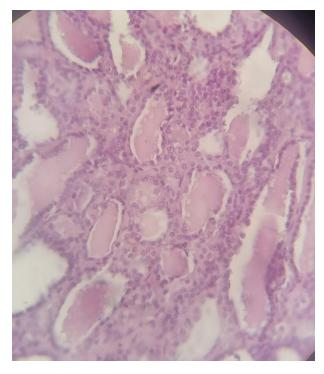

Figure 2B. Retrosternal soft tissue histology.

Thyroid tissue in which follicular structures of variable size are appreciated, some conglomerate, others dilated, with eosinophilic content of colloid appearance, lined by cubic cells without atypia. In some areas, there is fibrous and colloid degeneration.

cough, foreign body sensation, hemoptysis, and stridor, among others.<sup>2,5</sup> Treatment is dependent on the patient's presentation. Asymptomatic euthyroid patients do not usually require treatment and are kept under observation. For hypothyroid patients, treatment is with thyroid hormone replacement.<sup>3</sup> Surgical removal of the gland is the preferred approach in cases of hemorrhage, ulceration, obstructive symptoms, uncontrolled hyperthyroidism, and malignant neoplasia.<sup>2</sup> In most cases, the diagnosis of malignancy is reached after excision and biopsy of the mass. While rarely documented, there exists a less than 1% estimated risk of malignant transformation from ectopic thyroid tissue, with papillary carcinoma being the most prevalent subtype.<sup>2,5</sup> Other complications associated with thyroid ectopia include benign neoplasia, thyroiditis, and hypothyroidism.<sup>2</sup>

Based on a literature review of 25 cases,<sup>6-31</sup> 31 patients were identified to have ectopic thyroid tissue. Of the 31 patients, 22 (70.97%) were female, and 21 (67.76%) were 18 years or younger, with a median age of 14, ranging from 4 to 75 years. While most cases are typically identified through neonatal screening, it is noteworthy that in the Dominican Republic, thyroid studies are not routinely done as part of neonatal screening protocols due to their unavailability unless specifically requested by parents, particularly in private healthcare settings. It is essential to consider that ectopic thyroid tissue may undergo enlargement during periods of stress, potentially leading to symptomatic presentations later in life, as observed in this case.<sup>2</sup>

Regarding the location of the ectopic tissue, 26 (83.87%) of the patients had ectopia at the base of the tongue/lingual area. Other common locations included the sub-hyoid area (n=15, 48.39%), supra-hyoid (n=6, 19.35%), and the area anterior to the thyroid notch, submental region, and pre-hyoid with 9.68% each. The least frequent locations were the liver, the pre-tracheal area, the submandibular area, and the right paramedian line, as well as more unspecific locations, such as the floor of the mouth and neck, present in one patient each. During thyroid examination, the most common finding was swelling of the anterior line of the neck (n=23, 74.19%), followed by absent thyroid tissue in its usual location on palpation (n=4, 12.9%), lateral neck mass (n=1, 3.23%), whereas three (9.68%) of patients had a regular thyroid exam. Among the associated symptoms, five (16.13%) patients reported dysphagia, three (9.68%) odynophagia, and two (3.23%) reported hoarseness, cough, and dysphonia. Other symptoms listed included foreign body sensation, pain, and unspecific symptoms of hypo/hyperthyroidism. Regarding the chemical evaluation of thyroid function, TSH was normal in eight (25.81%) and elevated in twenty-one (67.74%) patients. Among the cases that reported fine needle aspiration (n=12, 38.71%), the findings included follicular cells (n=7, 58.33%) and colloid (n=3, 25%).

In conclusion, the presented case of dual ectopic thyroid tissue showcases this anomaly's remarkable rarity and diagnostic challenges. Recognizing the multifaceted nature of ectopic thyroid presentations is crucial for accurate diagnosis and appropriate management, especially in countries with limited or unavailable newborn screening. In such settings, heightened awareness, and expertise in recognizing the different presentations become imperative for healthcare practitioners to navigate the challenges posed by limited screening resources, ultimately contributing to enhanced healthcare delivery, and improved overall public health. This case adds to the limited literature, emphasizing the need for thorough investigation in complex clinical presentations.

## **Author Contributions**

All authors have reviewed the final manuscript prior to submission. All the authors have contributed significantly to the manuscript, per the International Committee of Medical Journal Editors authorship criteria.

- Substantial contributions to the conception or design of the work or the acquisition, analysis, or interpretation of data for the work; AND
- Drafting the work or revising it critically for important intellectual content; AND
- Final approval of the version to be published; AND
- Agreement to be accountable for all aspects of the work in ensuring that questions related to the accuracy or integrity of any part of the work are appropriately investigated and resolved.

# Disclosures

The authors have no conflicts of interest to disclose.

# **Corresponding Author**

Noemí Acevedo 510 W 45th, Manhattan, NY, 10036 Phone: +1 (829) 876 – 8197 Email: <u>n.acevedo@ce.pucmm.edu.do</u>

This is an open-access article distributed under the terms of the Creative Commons Attribution 4.0 International License (CCBY-NC-4.0). View this license's legal deed at https://creativecommons.org/licenses/ by-nc/4.0 and legal code at https://creativecommons.org/licenses/by-nc/4.0/legalcode for more information.

# REFERENCES

1. Agrawal Y. Ectopic thyroid tissue. *Cancer Therapy Advisor*. Published online January 17, 2019.

2. F AS. Ectopic thyroid. National Center for Biotechnology Information.

3. Ectopic thyroid tissue. Pathology Outlines - Ectopic thyroid tissue. Accessed September 25, 2023. <u>https://www.pathologyoutlines.com/topic/thyroidheterotopic.html</u>

4. Niknejad M. Ectopic thyroid: Radiology reference article. *Radiopaedia.org*. 2023;6. <u>doi:10.53347/rid-163832</u>

5. Noussios G, Anagnostis P, Goulis DG, Lappas D, Natsis K. Ectopic thyroid tissue: Anatomical, clinical, and surgical implications of a rare entity. *European Journal of Endocrinology*. 2011;165(3):375-382. doi:10.1530/eje-11-0461

6. Agrawal R, Varty S. Dual Ectopic Thyroid Gland in an Elderly Male: Double Trouble? *Indian J Otolaryngol Head Neck Surg.* 2019;71(S1):79-81. doi:10.1007/s12070-017-108 2-9

7. Al-Akeely MH. Dual thyroid ectopia. *Saudi Med J.* 2003;24(9):1021-1023.

8. Baik SH, Choi JH, Lee HM. Dual ectopic thyroid. *Eur Arch Otorhinolaryngol*. 2002;259(2):105-107. <u>doi:10.1007/s00405-0</u> 01-0419-9

9. Harisankar CB. Dual ectopic thyroid in the presence of atrophic orthotopic thyroid gland in a patient with acquired hypothyroidism: Evaluation with hybrid Single-Photon Emission Computed Tomography/Computed Tomography. *Indian J Nucl Med.* 2013;28(1):26. <u>doi:10.4103/0972-3919.11</u> 6808

10. Basu S, Nair N. Dual ectopic thyroid. *Indian Pediatr*. 2006;43(8):741.

11. Bayat MR, Vawda F, Campbell H. Dual ectopic thyroid. *Clin Radiol.* 2005;60(7):821-825. <u>doi:10.1016/j.crad.2005.0</u> 2.016

12. Chawla M, Kumar R, Malhotra A. Dual ectopic thyroid: case series and review of the literature. *Clin Nucl Med*. 2007;32(1):1-5. <u>doi:10.1097/01.rlu.0000249590.70176.58</u>

13. Kumar Choudhury B, Kaimal Saikia U, Sarma D, et al. Dual ectopic thyroid with normally located thyroid: a case report. *J Thyroid Res*. 2011;2011(159703):1-4. <u>doi:10.4061/20</u> <u>11/159703</u>

14. Dabas A, Khadgawat R, Bal CS. Dual ectopic thyroid: A rare entity. Dual ectopic thyroid tissue. *J Paediatr Child Health*. 2015;51(6):647-648. doi:10.1111/jpc.12593

Ghanem N, Bley T, Altehoefer C, Högerle S, Langer M.
 Ectopic thyroid gland in the porta hepatis and lingua. *Thyroid*.
 2003;13(5):503-507. doi:10.1089/105072503322021188

16. Hazarika P, Siddiqui SA, Pujary K, Shah P, Nayak DR, Balakrishnan R. Dual ectopic thyroid: a report of two cases. *J Laryngol Otol.* 1998;112(4):393-395. <u>doi:10.1017/s002221510</u> 0140563

17. Huang TS, Chen HY. Dual thyroid ectopia with a normally located pretracheal thyroid gland: case report and literature review. *Head Neck*. 2007;29(9):885-888. doi:10.100 2/hed.20604

18. Hussain D, Waheed S, Haider G, et al. Dual Ectopy of Thyroid Tissue: Intratracheal and in Nasopharynx, Associated with Normally Located Thyroid. *J Coll Physicians Surg Pak.* 2015;25(Suppl 2):S86-S88. doi:10.2015/JCPSP.S86S88

19. Jha PS, Rote-Kaginalkar V, Titare P, Jadhav MB.
Hemiagenesis of thyroid with dual thyroid ectopia: A rare case report. *Indian Journal of Radiology and Imaging*.
2018;28(01):14-17. doi:10.4103/ijri.ijri\_292\_17

20. Tripathi M, Agarwal K, Karunanithi S, Jain S. A case of dual ectopy thyroid along the thyroglossal tract demonstrated on 99mTc-Pertechnatate hybrid single photon emission computed tomography/computed tomography. *Indian J Nucl Med.* 2014;29(2):105-107. doi:10.4103/0972-3919.130300

21. Kim MS, Kong YH, Lee DY. A Case of Subclinical Hypothyroidism with Lingual and Right Pretracheal Ectopic Thyroid. *J Clin Res Pediatr Endocrinol*. 2015;7(2):148-150. do i:10.4274/jcrpe.1791

22. Kisakol G, Gonen S, Kaya A, et al. Dual ectopic thyroid gland with Graves' disease and unilateral ophthalmopathy: A case report and review of the literature. *J Endocrinol Invest*. 2004;27(9):874-877. doi:10.1007/bf03346284

23. Matta-Coelho C, Donato S, Carvalho M, et al. Dual ectopic thyroid gland. *BMJ Case Rep*. 2018;2018:bcr2018225506. doi:10.1136/bcr-2018-225506

24. Minichil F, Nour AS. Dual Ectopic Thyroid: A Case Report. *Ethiop J Health Sci*. 2022;32(Spec Iss 1):77-79. <u>doi:1</u> <u>0.4314/ejhs.v32i1.12S</u>

25. Misaki T, Koh T, Shimbo S, Kasagi K, Konishi J. Dual-site thyroid ectopy in a mother and son. *Thyroid*. 1992;2(4):325-327. doi:10.1089/thy.1992.2.325

26. Pierro A, Cilla S, Modugno P, Sallustio G. Incidental Finding of Dual Ectopic Thyroid on Computed Tomography Angiography. *J Clin Imaging Sci.* 2017;7(30):30. doi:10.4103/j cis.jcis\_21\_17 27. Dong R, Li K, Liu G, et al. Dual ectopic thyroid with lingual and anterior hyoid ectopic thyroid tissue in a Chinese girl. *Saudi Med J.* 2012;33(10):1125-1127.

28. Seok H, Oh SJ, Ha WC, Son HS, Sohn TS. Dual ectopic thyroid presenting with an anterior neck mass. *Korean J Intern Med.* 2015;30(1):129-130. doi:10.3904/kjim.2015.30.1.129

29. Sood A, Seam RK, Gupta M, et al. Dual ectopic thyroid: a case report with review of literature. *Iran J Radiol.* 2011;8(1):29-32.

30. Sood A, Jain TK, Meena RS, Bhatia A, Bhattacharya A, Mittal BR. Dual thyroid ectopia-role of thyroid scintigraphy and neck ultrasonography. *Indian J Nucl Med*. 2015;30(4):338. doi:10.4103/0972-3919.164023

31. Ulug T, Ulubil SA, Alagol F. Dual ectopic thyroid: report of a case. *J Laryngol Otol*. 2003;117(7):574-576. <u>doi:10.1258/0</u> 02221503322113076